



PHOVIA

Canine Cases



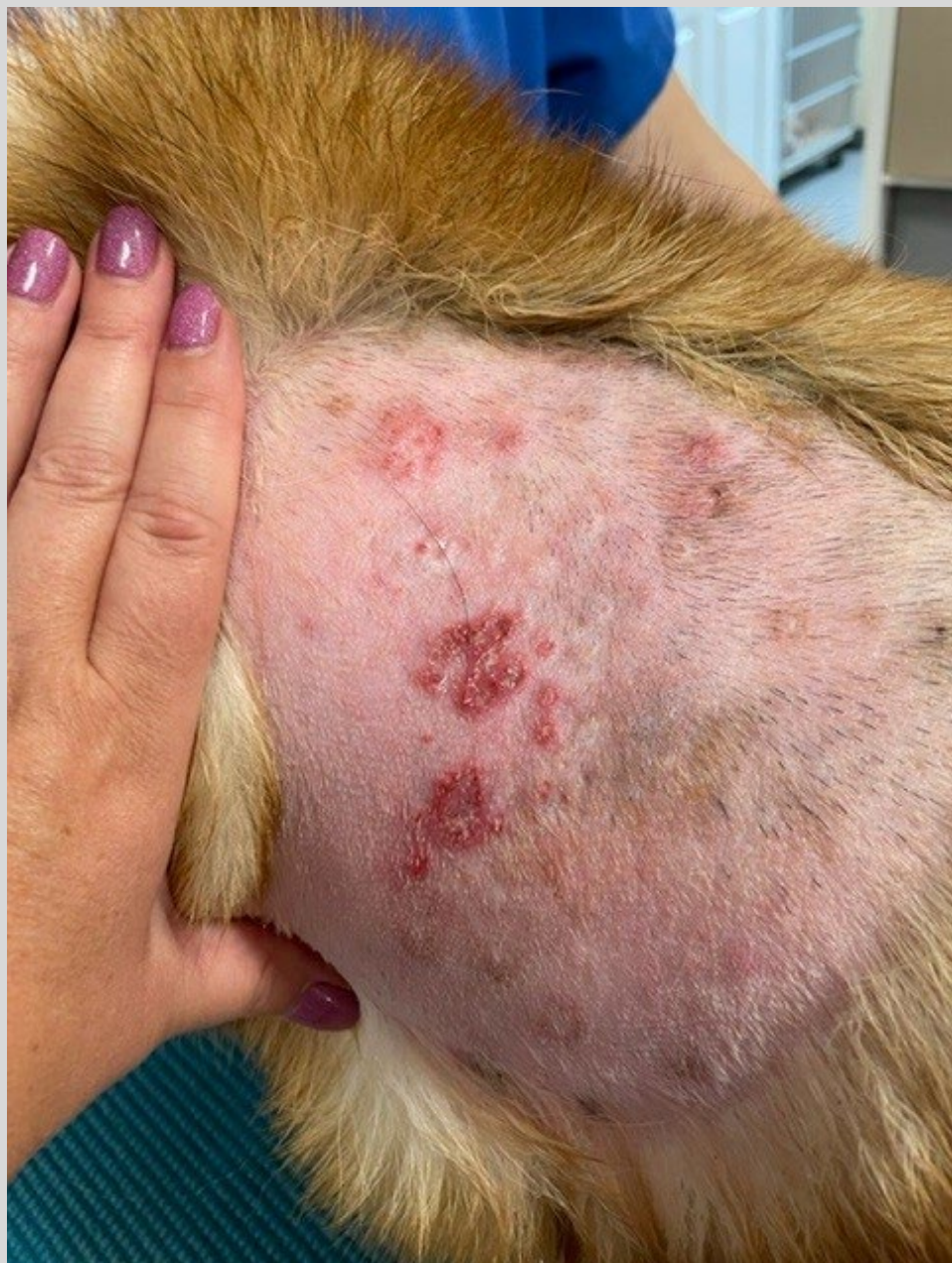

July 20, 2022 Phovia #1 9 y/o MN Corgi with Pyoderma

150 mg Clindamycin for 7 days because of multifocal lesions. Most severe lesions received Phovia applications

SUBMITTED BY DR. MELISSA ROBERTS
KENNESAW MOUNTAIN ANIMAL
HOSPITAL



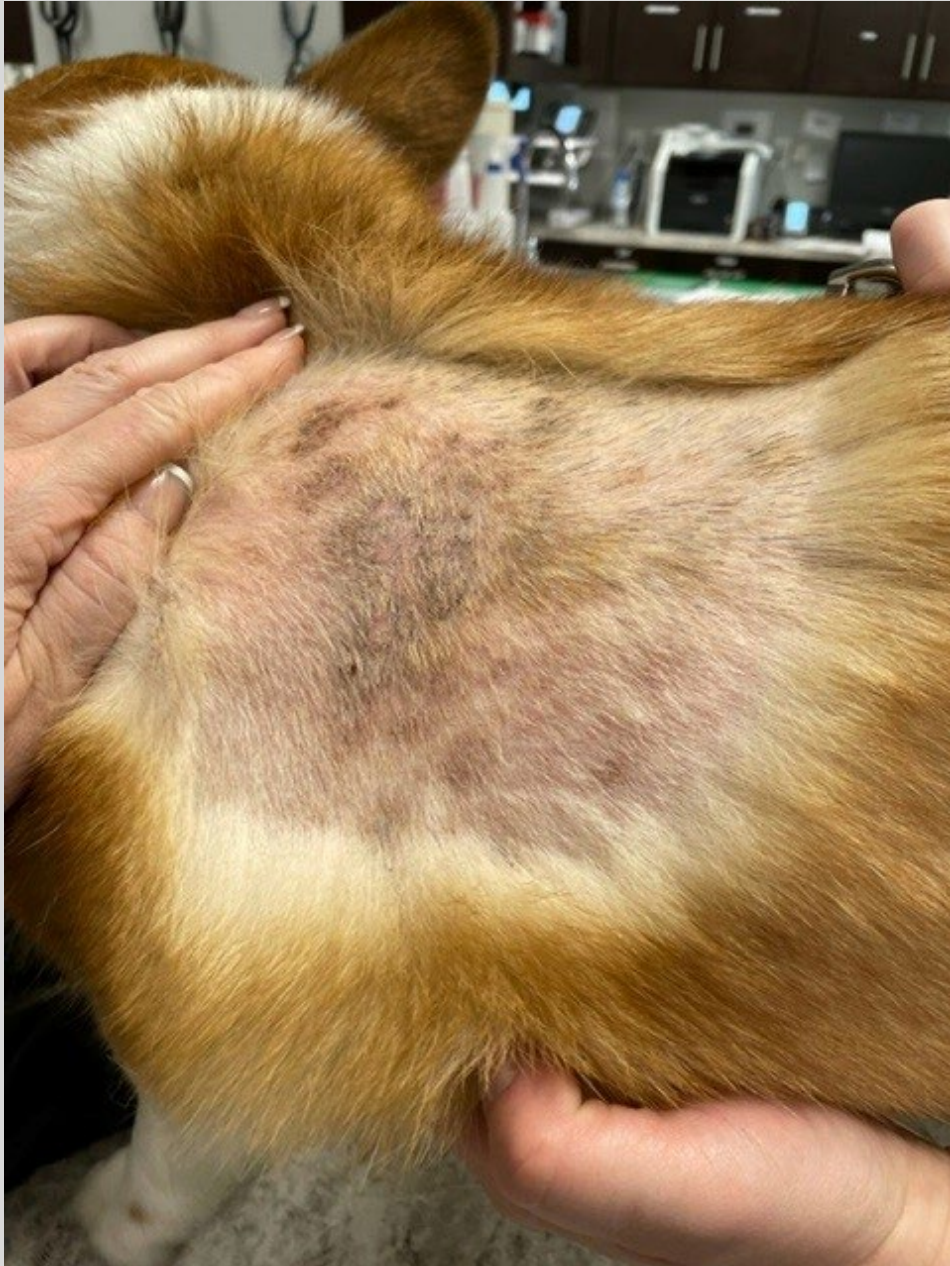

July 27, 2022 Phovia #2 and last 9 y/o MN Corgi with Pyoderma

150 mg Clindamycin for 7 days because of
multifocal lesions. Most severe lesions received
Phovia applications
No relapses by 1/11/2023

SUBMITTED BY DR. MELISSA ROBERTS
KENNESAW MOUNTAIN ANIMAL
HOSPITAL



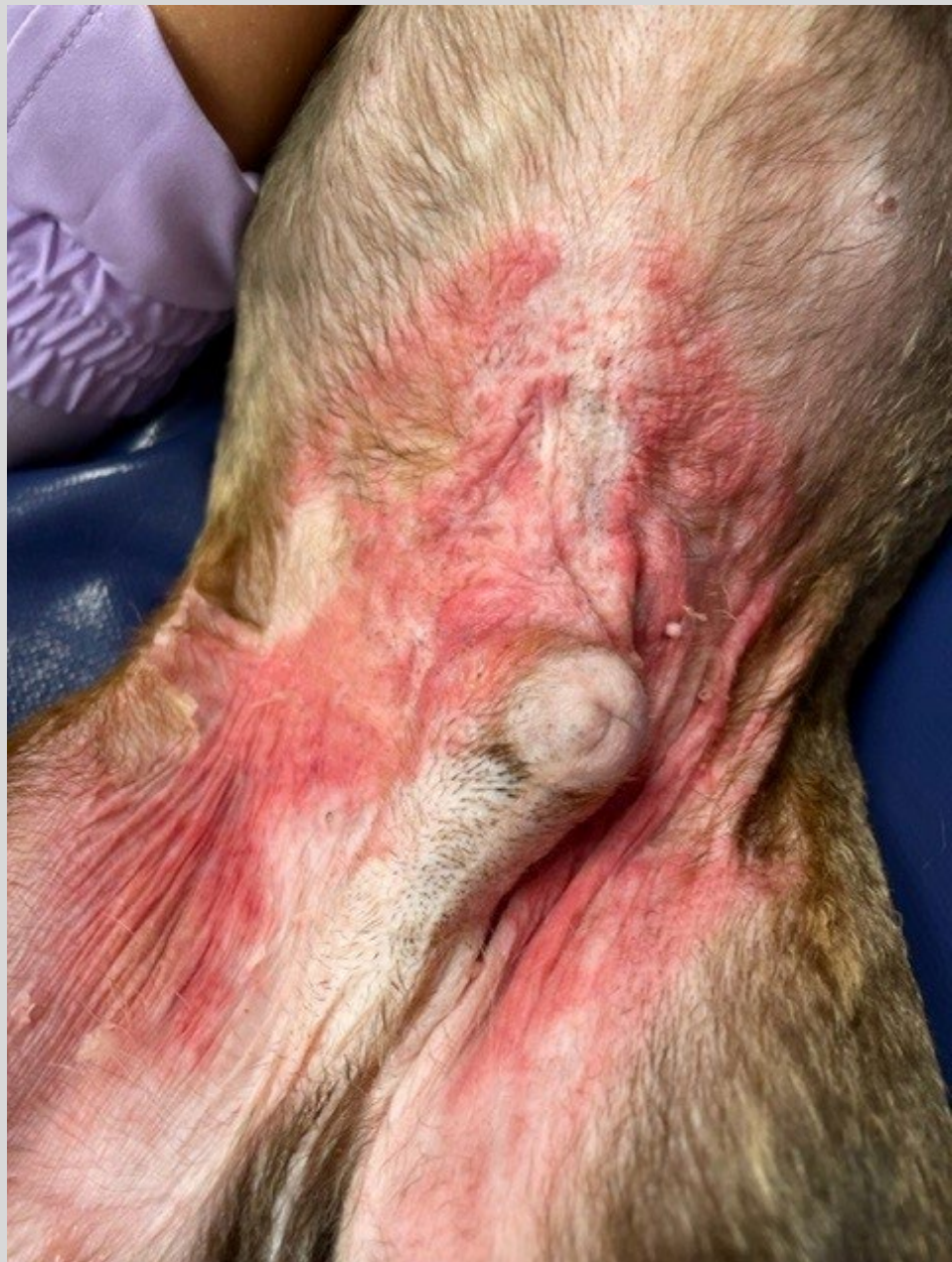

July 13, 2022

Phovia #1

4 y/o MN French Bulldog
with Atopy, Recurring
Pyoderma, Otitis

Royal Canin Selected Protein Diet, Apoquel, Ournia,
Hydroxyzine HCl 25 mg, Ketoseb PS Shampoo, Temaril-P,
Cytopoint

SUBMITTED BY DR. MELISSA ROBERTS
KENNESAW MOUNTAIN ANIMAL
HOSPITAL



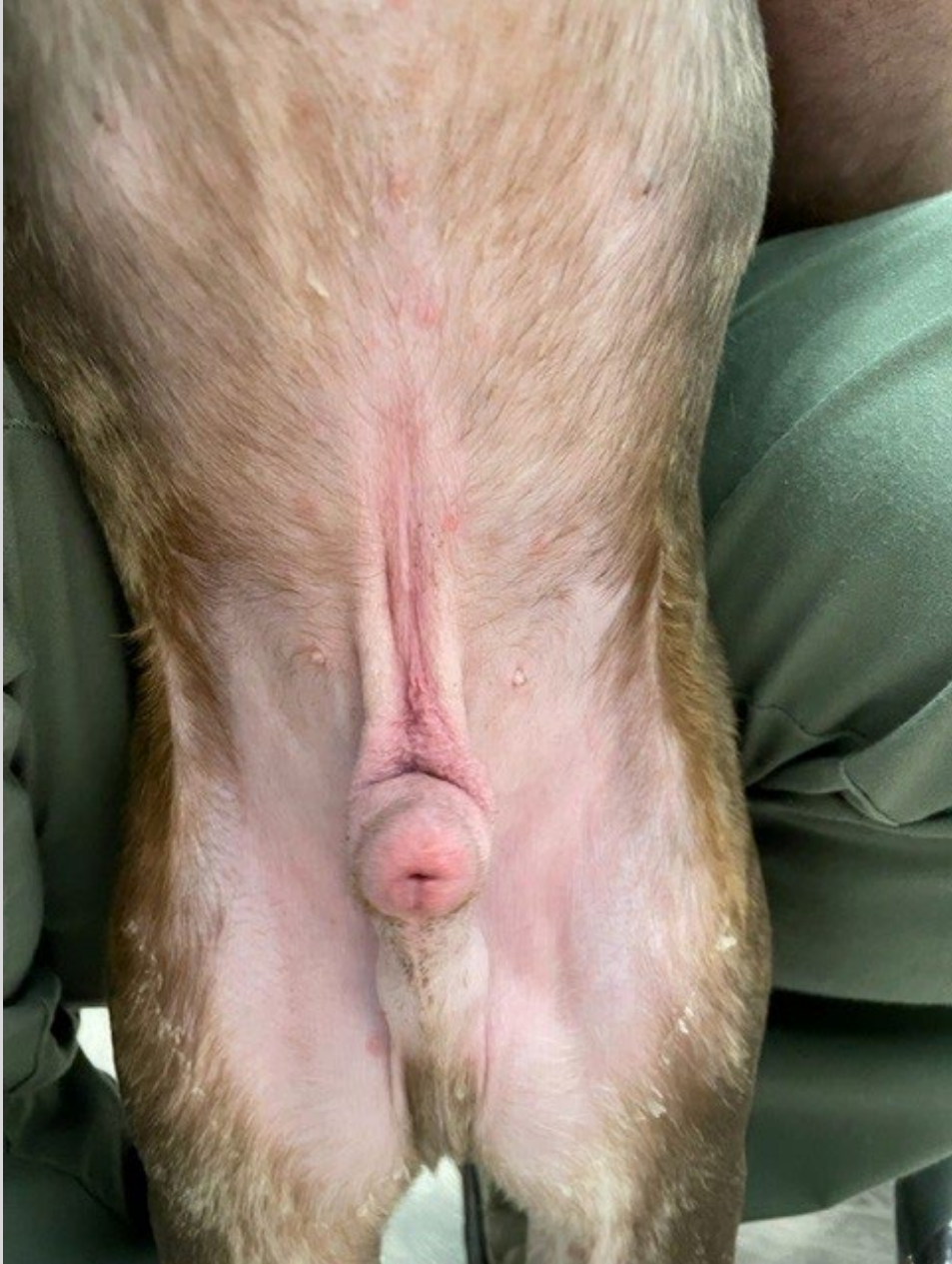

July 16, 2022

Phovia #2

4 y/o MN French Bulldog
with Atopy, Recurring
Pyoderma, Otitis

Royal Canin Selected Protein Diet, Apoquel, Osrnia,
Hydroxyzine HCl 25 mg, Ketoseb PS Shampoo, Temaril-P,
Cytopoint

Last follow up 7/30/22 and no bacterial pyoderma
relapse by 1/11/2023

SUBMITTED BY DR. MELISSA ROBERTS
KENNESAW MOUNTAIN ANIMAL
HOSPITAL



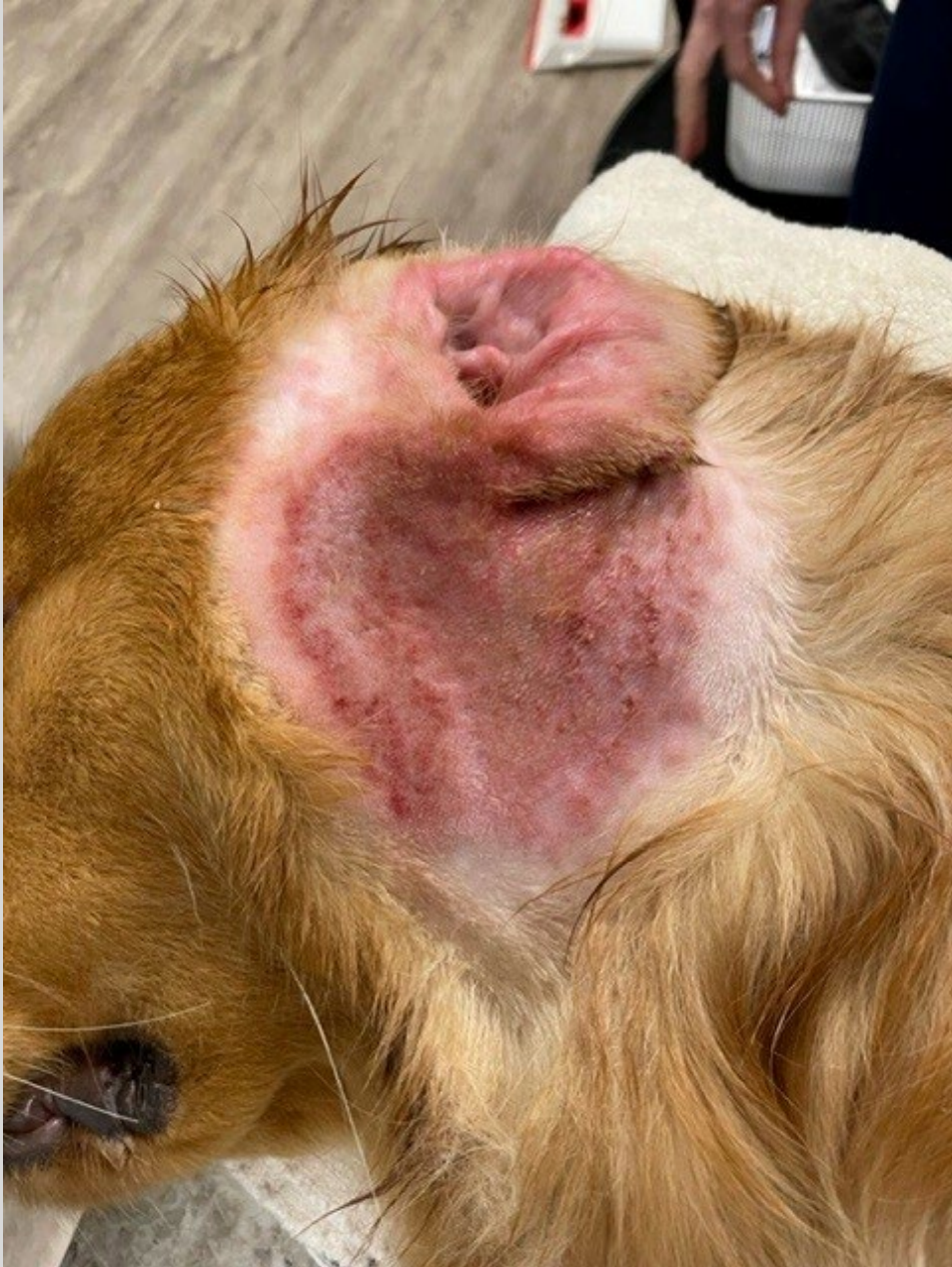

July 18, 2022
Phovia #1
20-month-old FS
Golden with Otitis
and Pyoderma

375 mg Clavacillin, sedation to clip, clean, and
Phovia .

SUBMITTED BY DR. MELISSA ROBERTS
KENNESAW MOUNTAIN ANIMAL
HOSPITAL



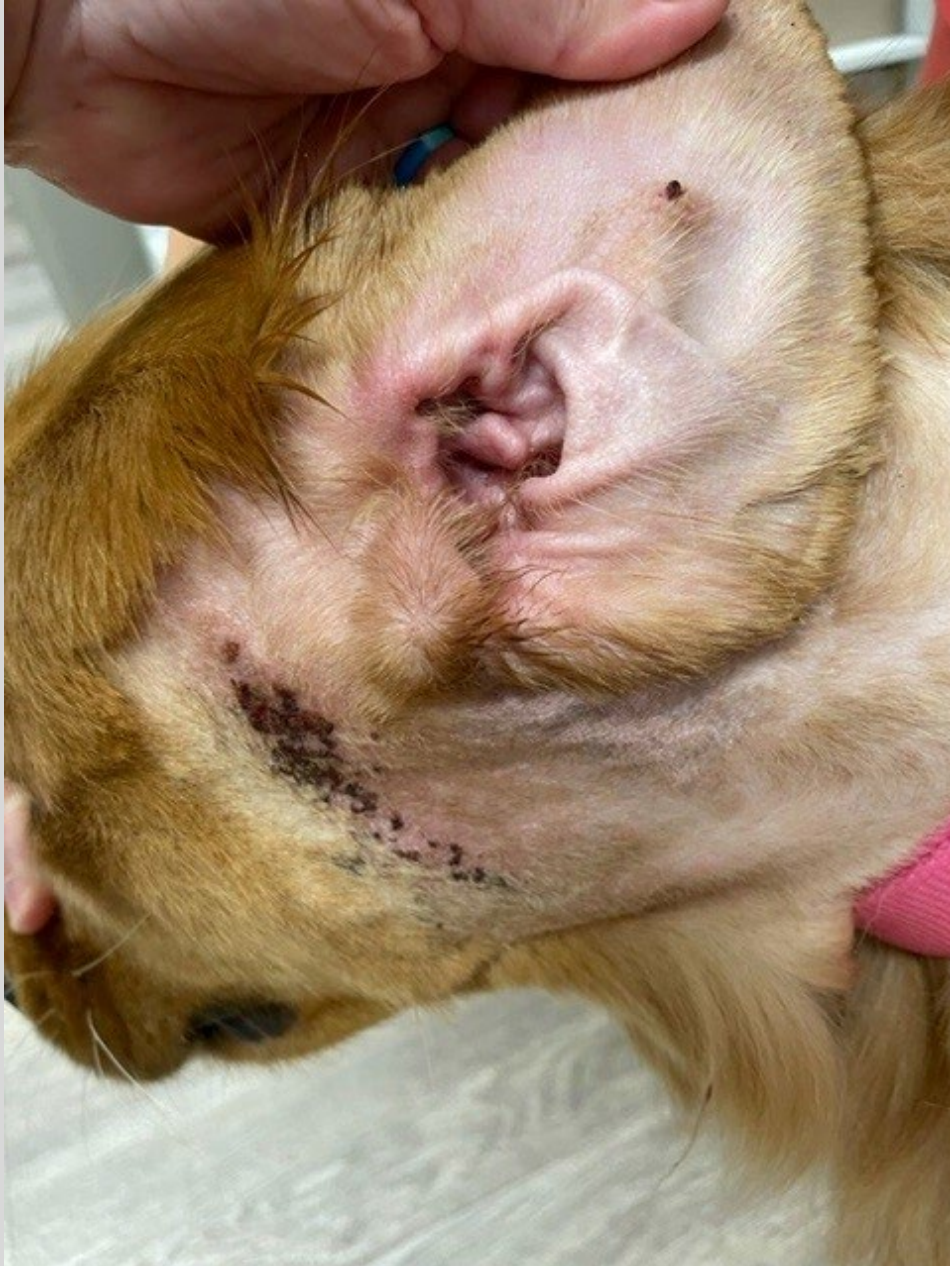

July 25, 2022
Phovia #2
20-month-old FS
Golden with Otitis
and Pyoderma

No recurrence by 1/11/2023

SUBMITTED BY DR. MELISSA ROBERTS
KENNESAW MOUNTAIN ANIMAL
HOSPITAL